

MTI HAYATABAD MEDICAL COMPLEX PESHAWAR

DEPARTMENT OF MEDICAL IMAGING

Hayatabad Medical Complex, Peshawar.

Phone: 9217140-7 Ext: 231

radhmc9@gmail.com

Dr. Mehreen Samad
F.C.P.S
Professor / Head
Radiology Department

Dr Ghazala Wahid
F.C.P.S
Assistant Professor

Dr Adnan Ahmad
F.C.P.S
Assistant Professor

Dr Naila Tamkeen
F.C.P.S
Assistant Professor

Dr Mahnoor Rehman
F.C.P.S
Assistant Professor

Dr Sahar Faheem
F.C.P.S
Specialist Registrar

Dr Humna Imdad
F.C.P.S
Specialist Registrar

Dr Uzma Badshah
F.C.P.S
Specialist Registrar

Name: Abdullah

Sex: Male

Age: 26 Years

Dated: 22.4.24

X-RAY BOTH HIP JOINTS

- *Joint spaces appear normal.*
- *No fracture or deformity seen.*
- *No cortical break seen.*
- *Proximal femoral shaft appear normal bilaterally.*
- *Bone density appears normal.*
- *No soft tissue swelling seen.*

CONCLUSION

Normal x-ray study of hip joint.

For Dr Samiya
Consultant Radiologist

NB: All doctors are requested to please provide complete history of the patient while you refer him / her for CT / MRI
Ultrasound or any other imaging modality. All reports will not be generated.





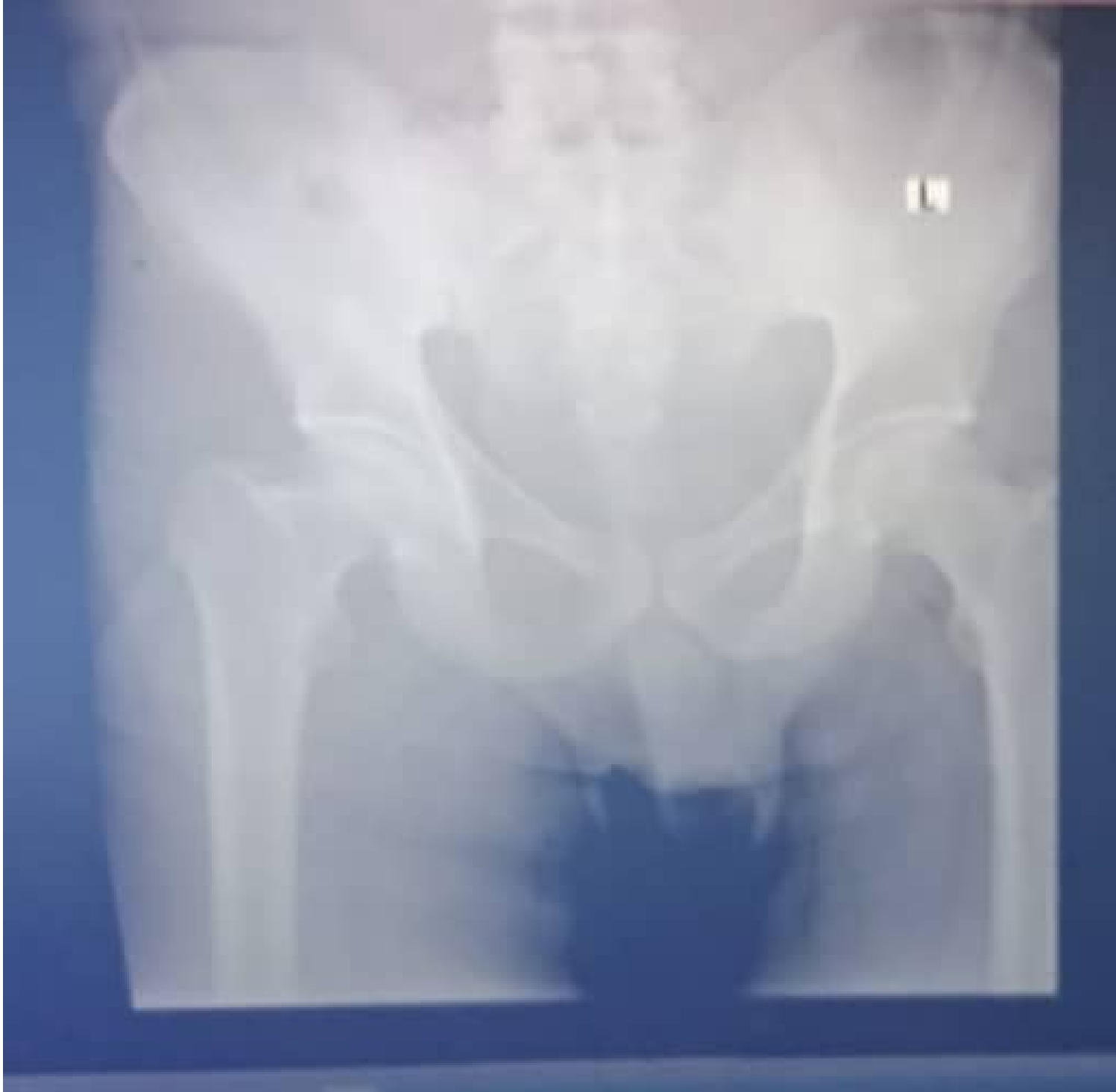

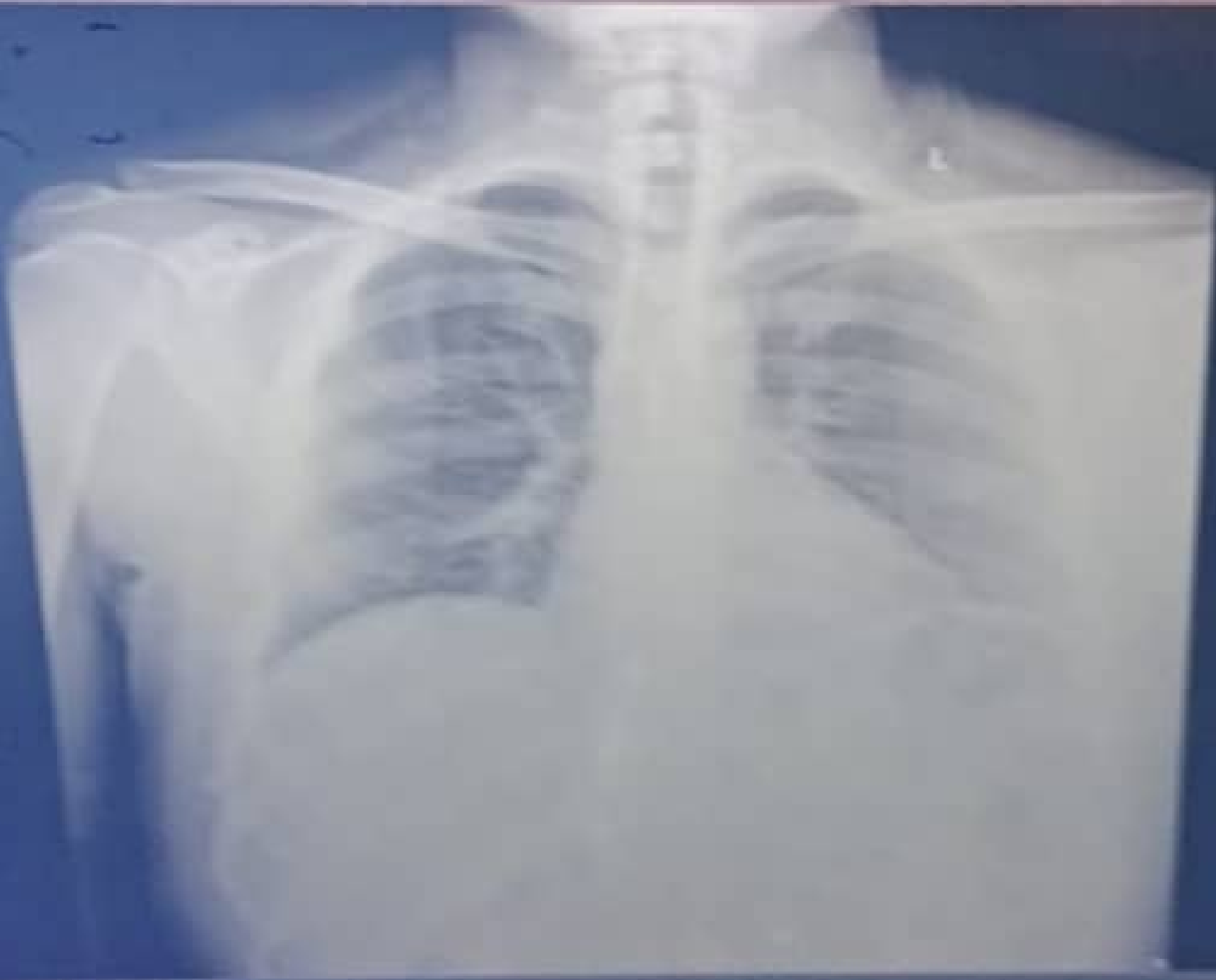

10007 CHEST

