

REPORT

OBSTETRIC ULTRASOUND

464399

Name Mehmooz OPD No 17/10/24

• A signal, alive, intrauterine pregnancy is seen
Corresponding to 36+6d weeks gestational age.

• Fetal cardiac activity is normal: Yes / No

• Fetal lie is longitudinal with Breech presentation
• Amniotic fluid is adequate: Yes / No ↓ moderate - Low

• Placenta is Anterior, no Previa.

• Fetal stomach, urinary bladder, spine and 4-chamber view of the heart are normal

Fetal Measurements:

BPD 8.8 cm

FL 7.0 cm

AC 26.0 cm

EFBW 2.0 kg ↓

EDD 17-11-24

Remarks Breech presentation at time of scan. Low amniotic fluid.

Dr. _____

Date 19/10/24

TOSHIBA 20241019.104924 ID 20241019.104924.Name F
CHRISTIAN HOSPITAL, QUETTA OB 2 GA 35 w 6 d 13/10/2024 10:51:40 AM



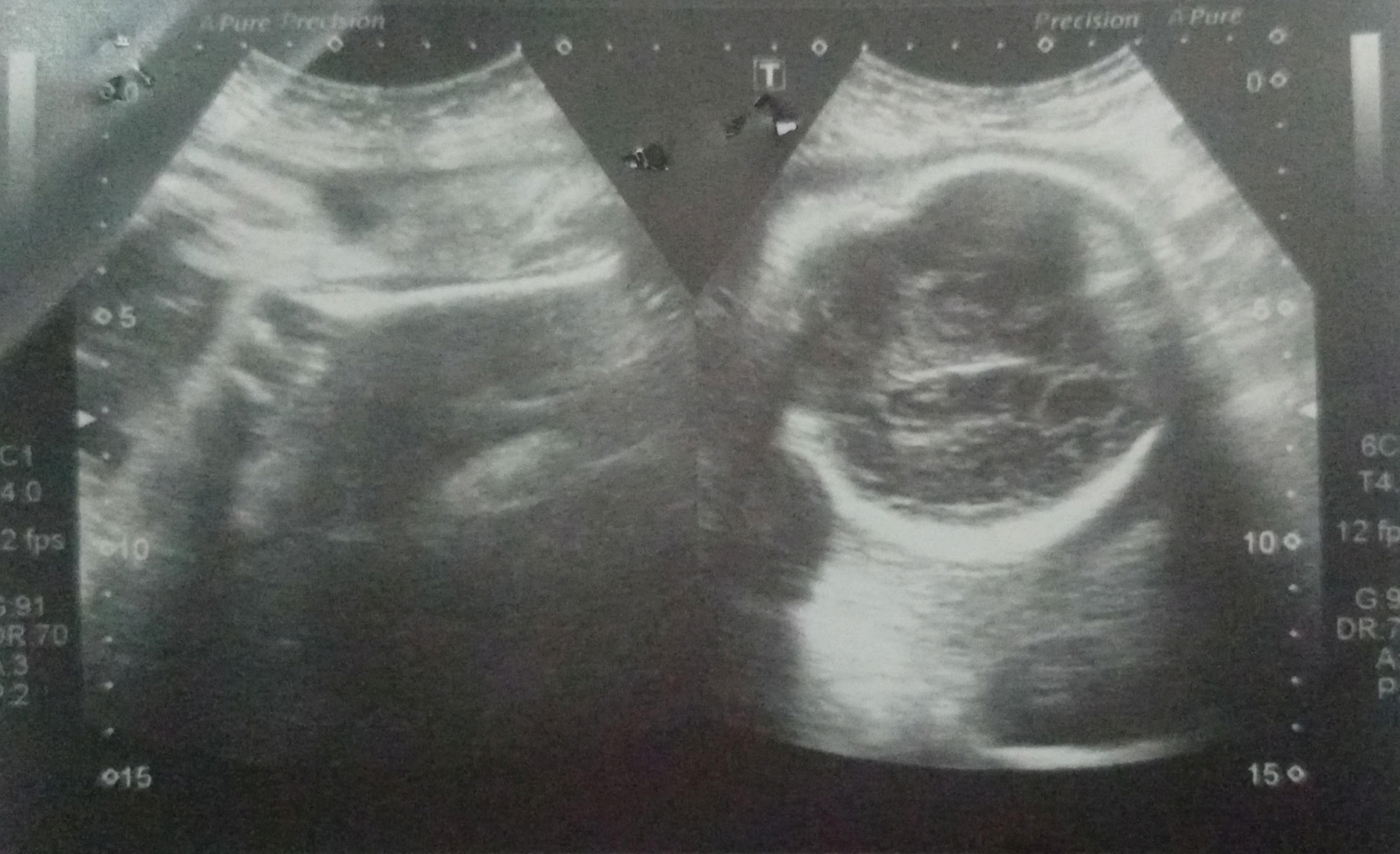

Fetus A (dd/mm/yyyy)
GA 35 w 6 d EDD 17/11/2024
8 / # 1 / 1