

ASSOCIATE PROFESSOR

Dr. Ibqar Azeem

MBBS (Gold Medalist), MCPS, FCPS, CHPE

General & Laproscopic Surgeon

Visiting Surgeon

Mercy Teaching Hospital, Peshawar.



PMDC #: 13791-N

ایسوسی ایٹ پروفیسر
ڈاکٹر ایبکار عظیم

ایم بی بی ایس (گولڈ میڈلسٹ)، ایم سی پی ایس، ایف سی پی ایس

جنرل اینڈ لاپروسکوپک سرجن

وزنگ سرجن

مری ٹچنگ ہسپتال، پشاور

Name: Samina Age: M Sex: F Date: 7/1/24

do
Lump in RT flank — 6 Yrs
↑ in size
Intermittently

Samina
H2N°
No of 7 small lumps

D: Lipoma
Prx: Excision/Biopsy

Admit PAC

Amjad

AS
10x12 cm firm painless
lump subcutaneous
in RT dorsal
region

Prx
US of Lump
FSL 13:1
RSD - 88
H2S
H2W
H2V | neg.

ASSISTANT PROFESSOR
Dr. Ibqar Azeem
MBBS (Gold Medalist), MCPS, FCPS
General & Laproscopic Surgeon

رابطہ نمبر: 0312-1997189

چھٹی بروز ہفتہ اتوار

NOT VALID FOR COURT

کلینک: کمرہ نمبر 115، پہلی منزل، پاک میڈیکل سنٹر، خیبر بازار، پشاور



A Plus Medical Laboratory



Patient's Name	SAMINA	Age:	34Y	Sex:	FEMALE
Patient's ID:	944	Ref. By:	DR.IBQAR AZEEM		
Date In:	7-Nov-23	Date Out:	7-Nov-23		
Specimen Type:	BLOOD	Specimen	Taken In Lab		
Tests Required:	Full Blood Count,				

HEMATOLOGY REPORT

Test	Result/Unit	Normal Ranges
Hb%	13.1 G/dl	(M) 13.0 - 18.0 (F) 11.5 - 16.0
TOTAL RBCs	4.5 X10 ¹² /L	(M) 4.5 - 6.5 (F) 4.0 - 6.2
P.C.V	37.4 vol %	(M) 40 - 57 (F) 37 - 47
M.C.V	82.7 fl	80 - 100
M.C.H	29.1 pg	28 - 33
M.C.H.C	35.1 gm/dl	32 - 38
TLC:-	9,200 / μ L	4000 - 11000
DLC: ,		
Neutrophils	53 %	45% --- 75%
Lymphocytes	34 %	25% --- 50%
Eosinophils	06 %	02% --- 05%
Monocytes	07 %	01% --- 08%
Basophils	00 %	00% --- 00%
Myelocytes	00 %	00% --- 00%
Platelets	262,000 / μ L	150,000 --- 400,000



311-9882882 / 0300-1393966
 95 Pak Medical Center Khyber Bazar Peshawar

All Queries / Discrepancies. if any May be referred to our
 Lab within 24 Hrs for Free Re-evaluation

lusmedicallaboratory011@gmail.com

Not Valid For Court



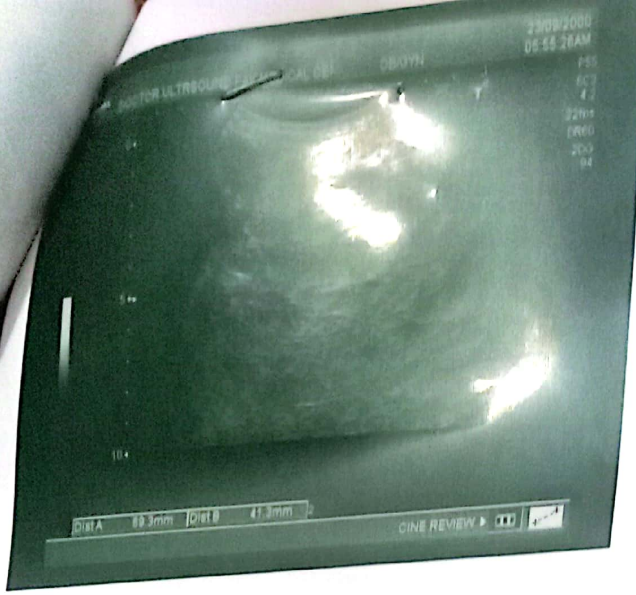

نسرين كلر ڈاپلر الٹراساؤنڈ

ڈاکٹر نسرين بہادر

ڈاگنوسٹک ایمنجنگ سپیشلسٹ
(الٹراساؤنڈ، میمو گرافی اینڈ نیو کلر سکین)

Date: 7
November 2023

Referral No:

ULTRASOUND ABDOMEN

- **LIVER**
Liver is normal in size with diffuse fatty infiltrative change. No focal lesion or dilated channels seen. Portal vein has normal caliber.
- **GALLBLADDER**
Gallbladder is normal in size and shape. No mass, calculus or thickening of its wall is seen. No fluid collection is seen around it. CBD is of normal caliber.
- **PANCREAS**
It shows normal echotexture. No mass/ focal lesion is seen.
- **SPLEEN**
Spleen is normal in size and echopattern. No focal lesion is seen.
- **RIGHT KIDNEY**
Normal in size, shape and echotexture. No mass, calculus or hydronephrosis is seen. A cyst measuring 19mm x 19mm seen in upper pole.
- **LEFT KIDNEY**
Normal in size, shape and echotexture. A calculus measuring 7.8mm is seen in mid calyx No mass, cyst, or hydronephrosis is seen.

PELVIS

Scan shows uterus normal in size, shape and echopattern.
No focal mass is seen in the uterus.
Endometrial thickness is 5mm
Both ovaries are normal in size.
No adnexal mass is seen.
No free fluid is noted in the cul-de-sac.
Normal urinary bladder.

CONCLUSION

- Δ Fatty Liver
- Δ Right renal Cyst
- Δ Left renal calculus
- Δ Subcutaneous Hyper echoic lesion measuring 6.9 x 5cm seen in right flank....LIPOMA

Dr. Nasreen

Pak Medical Center

Add: Room No# 114 First Floor Pak Medical Center
Near Karachi Market Khyber Bazar Peshawar

0315-9167558
0340-9248887