

Abbas Diagnostic Ultrasound

Dr. Noareen Noor

M.B.B.S, R.M.P.

ULTRASOUND SPECIALIST



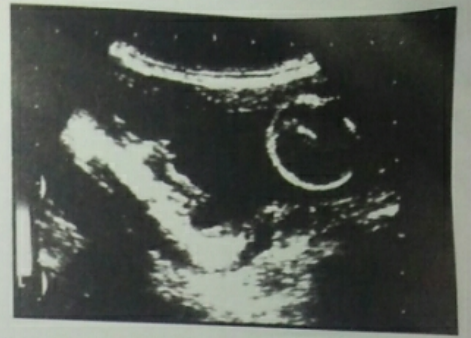

Pt: Name: Mrs. Shaheen Date: 14.11.2020 Age: _____
Ref: by: Dr. Zeenat Sheikh

Dear Doctor,

Tank you for refering this patient.

No: of fetuses Single

Presentation: Cephalic

Placenta: Ant high

Amniotic Fluid Volume: Adequate

Biparietal Diameter: 8.6cm

Femur length: 6.6cm

Fetal anatomy: Normal 34±

The ultrasound gestation age was _____ weeks.

COMMENTS:

Single alive fetus of 34± weeks Cephalic presentation.

District _____

CRP. No. 5170

Facility Name: _____

Name: Shaher Age: 29 Sex: _____

Father's / Husband's Name: _____

Monthly OPD Serial No.: _____

Provisional Diagnosis: Phleg Ky C=601

Date:

Clinical Findings / Investigations / Treatment / Referral / Test Findings

6/4

9 month Amu
Drassu

BP 100/80 mmHg

L. sec-9 on 24-11-20

P/A

40p 34 wk tab flaps/wat
fits eve Emphyse sac

Presutetmi cephalu

Camb-clini -ve.

1-1
O.R.S